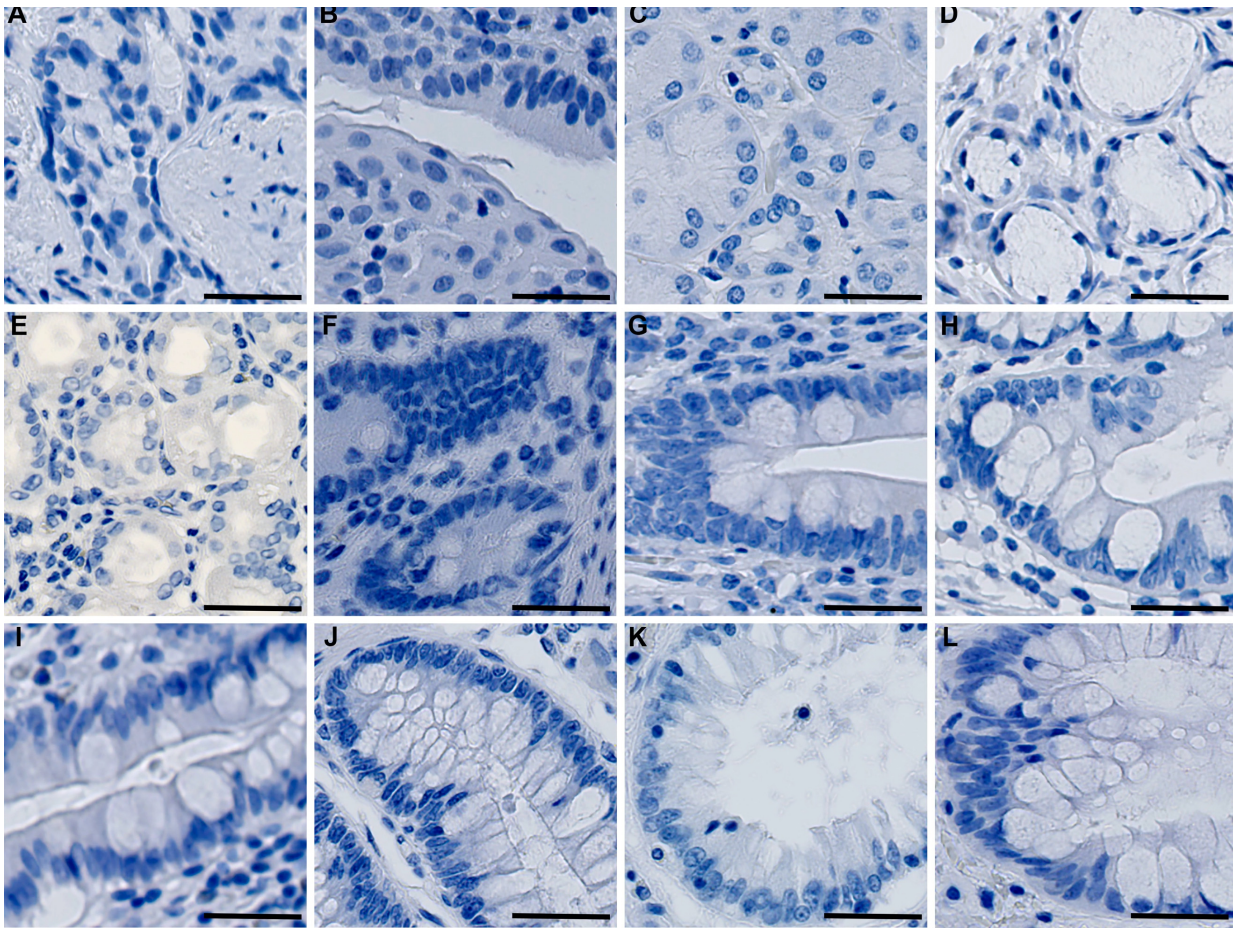
Supplementary figure 1: Isotype control of the digestive tract. A) Oral cavity, B) Tongue, C) submandibular gland, D) Esophagus, E) Stomach, F) Duodenum, G) Jejunum, H) Ileum, I) Caecum, J) Colon, K) Rectum, L) The anal canal. All pictures are shown in 20x magnification, bar indicates 50 μm .



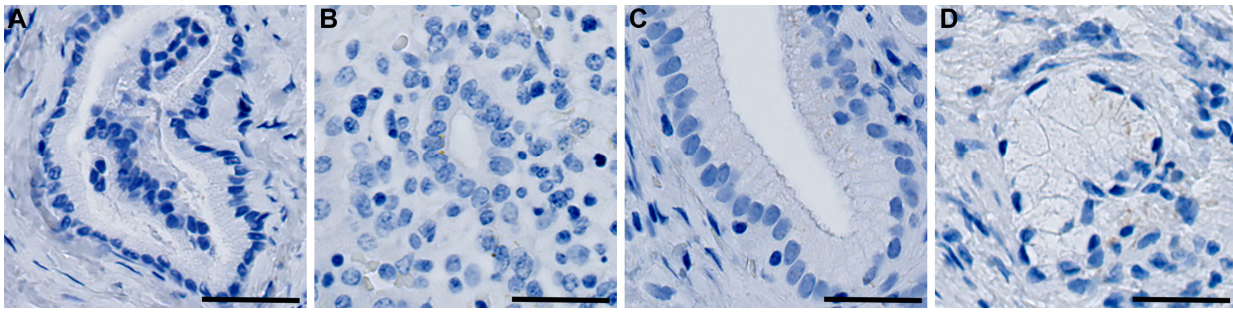

Supplementary figure 2: Isotype control of the human liver, gallbladder and pancreas. A) Adult liver, B) Fetal liver, C) Gall bladder, D) Pancreas. All pictures are shown in 20x magnification, bar indicates 50 μm .



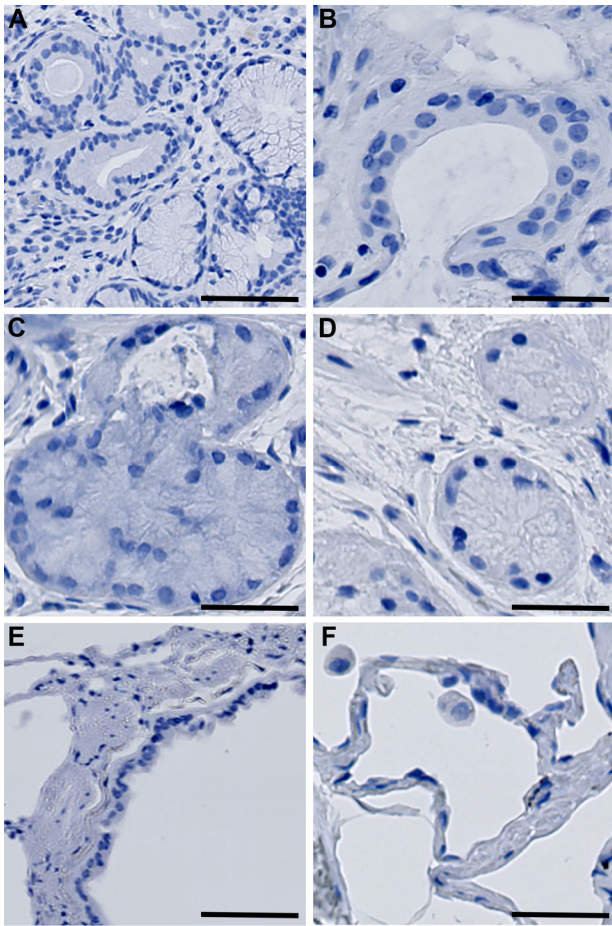

Supplementary figure 3: Isotype control of the respiratory system. A) Nasal fossa, B) Pharynx, C) Trachea, D) Bronchi, E) Bronchioles, F) Alveoli. All pictures are shown in 20x magnification, bar indicates 50 μm



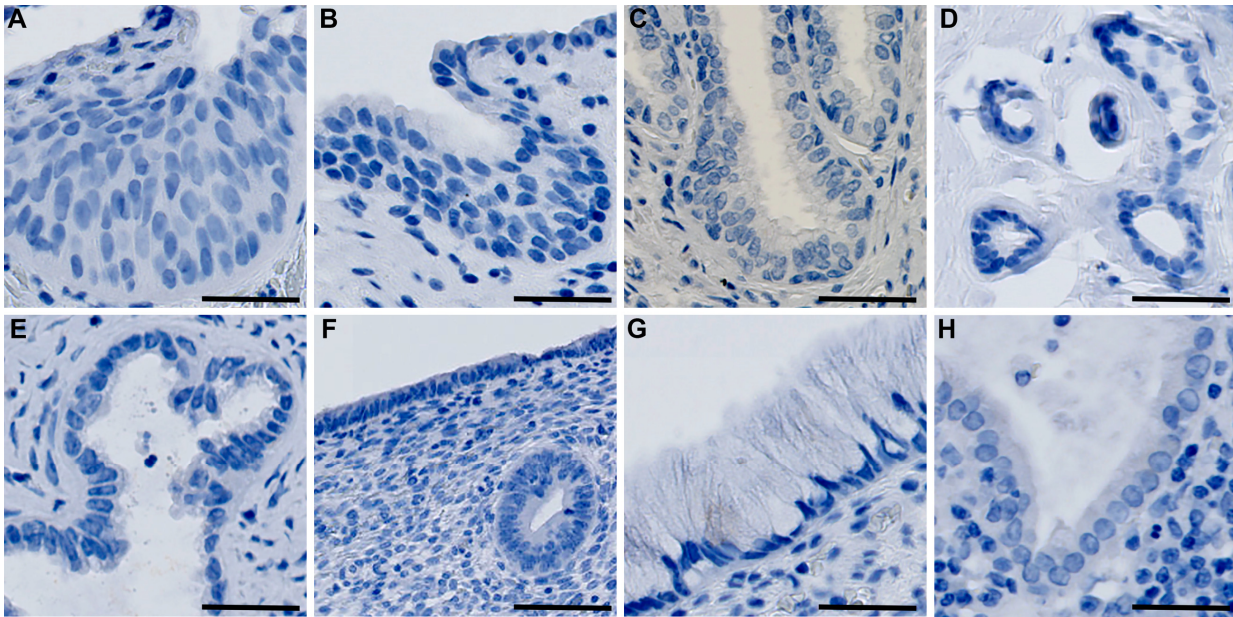

Supplementary figure 4: isotype control of the urogenital tract. A) Urinary bladder, B) Urethra, C) Prostate, D) Mammary gland, E) Fallopian tube F) Uterine body, G) Uterine cervix, H) Uterine portio. All pictures are shown in 20x magnification, bar indicates 50 μ m.