Case 1. A small PcomA aneurysm. (a) 2D-DSA; (b) 3DRA



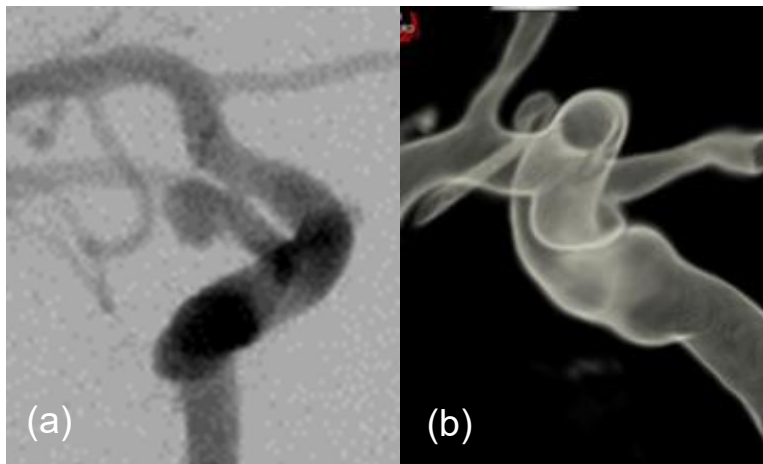

Case 2. A small supraclinoid ICA aneurysm. (a) 2D-DSA; (b) 3DRA



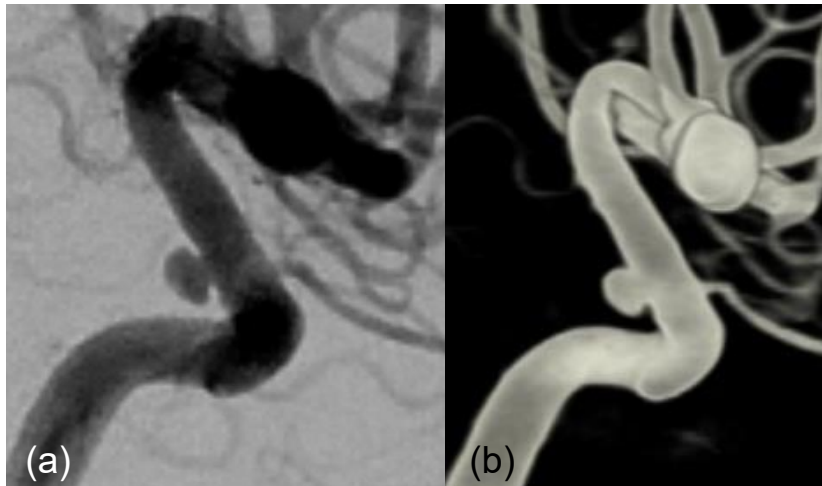

Case 3. A small supraclinoid ICA aneurysm. (a) 2D-DSA; (b) 3DRA



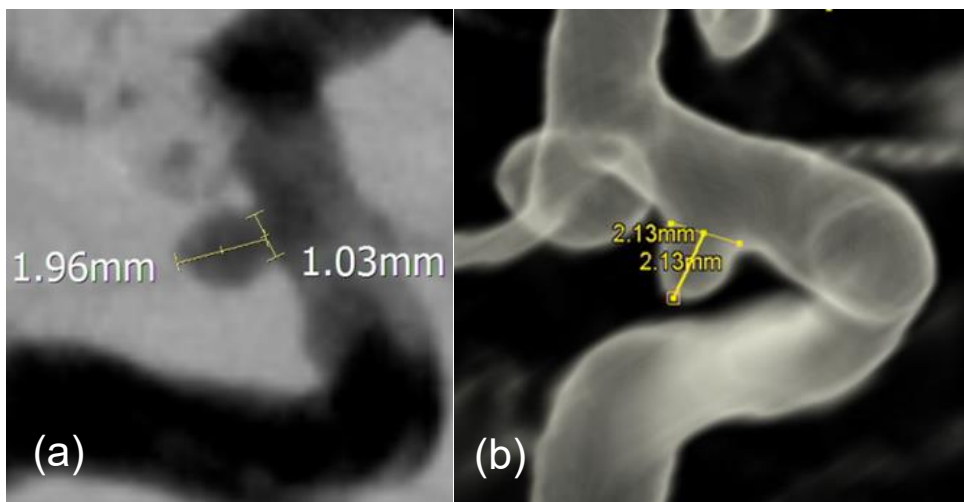

Case 4. A small Acom aneurysm (a) 2D-DSA; (b) 3DRA



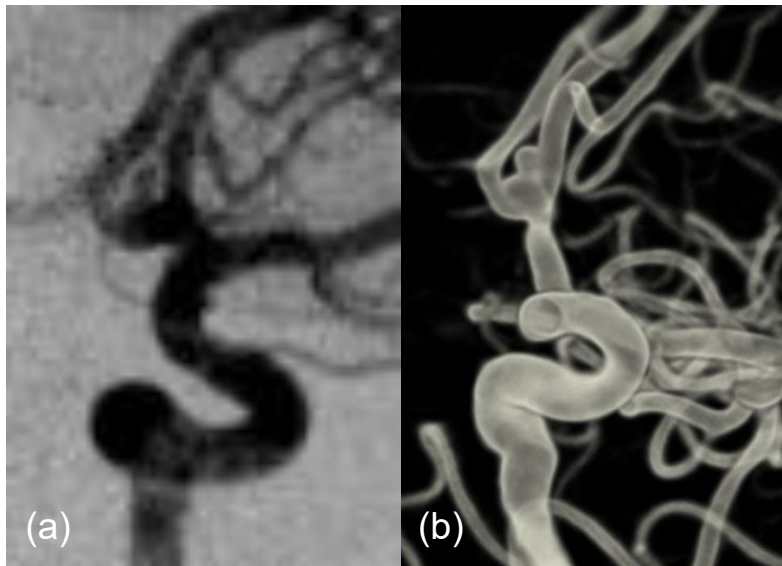

Case 5. A small PICA aneurysm. (a) 2D-DSA; (b) 3DRA



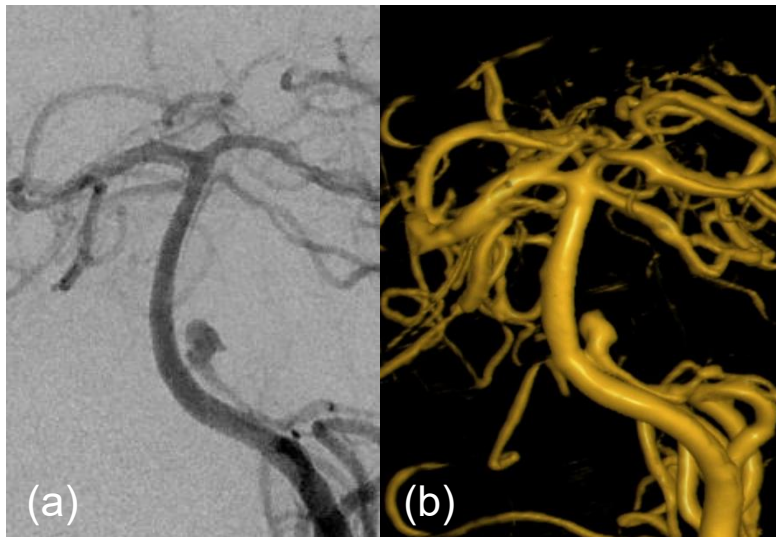

Case 6. A small PICA aneurysm. (a) 2D-DSA; (b) 3DRA



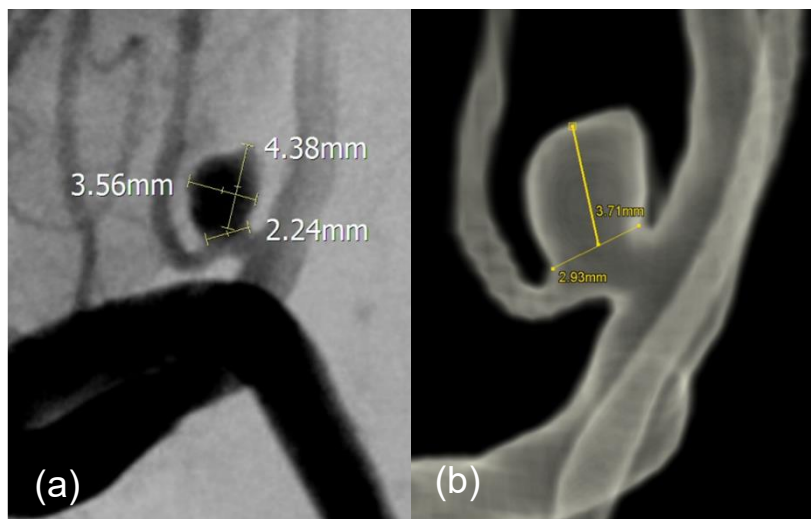

Case 7. A small Acom aneurysm (a) 2D-DSA; (b) 3DRA



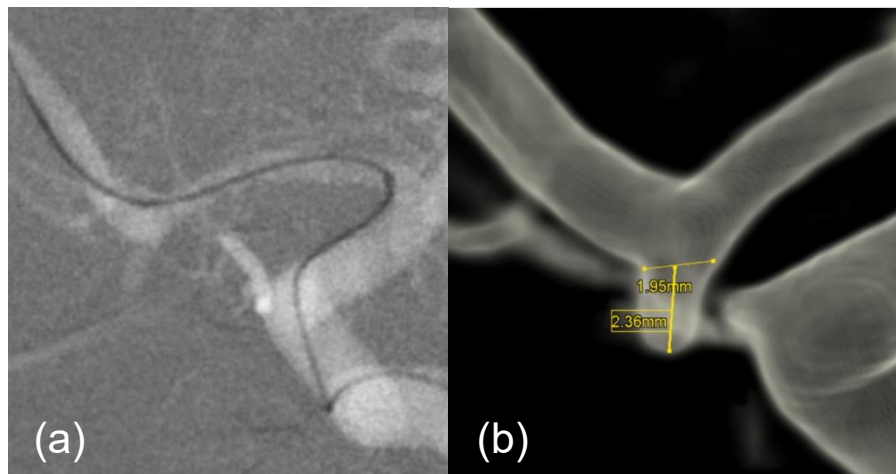

Case 8. A small Acom aneurysm (a) 2D-DSA; (b) 3DRA

