JVDI: Supplementary material

Halley MA, et al. Mandibular squamous cell carcinoma in two psittacines

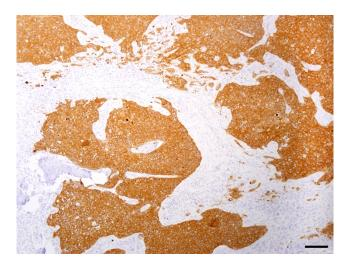

Supplementary Figure 1. Photomicrograph of a mandibular squamous cell carcinoma in a green-winged macaw. Cytoplasm of neoplastic cells is strongly pancytokeratin positive by immunohistochemistry. Pancytokeratin AE1/AE3. Bar = $100 \mu m$.