APPENDIX 1

Figure i: Bland-Altman plot for the agreement of the ABC in a sample of adults with a) unilateral transibial amputation of vascular etiology, b) unilateral transferoral amputation or bilateral amputation of any etiology (n= 20).

a)

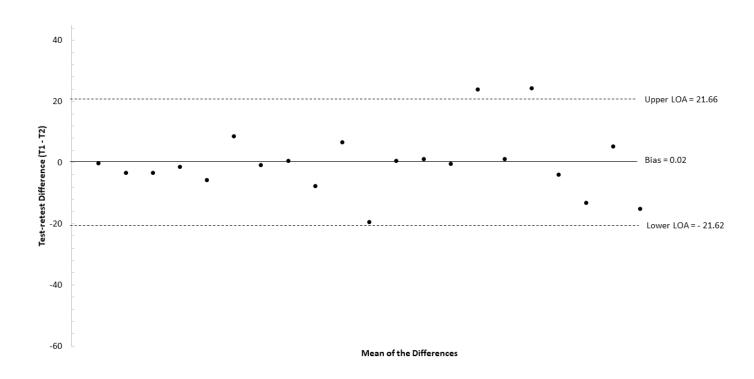

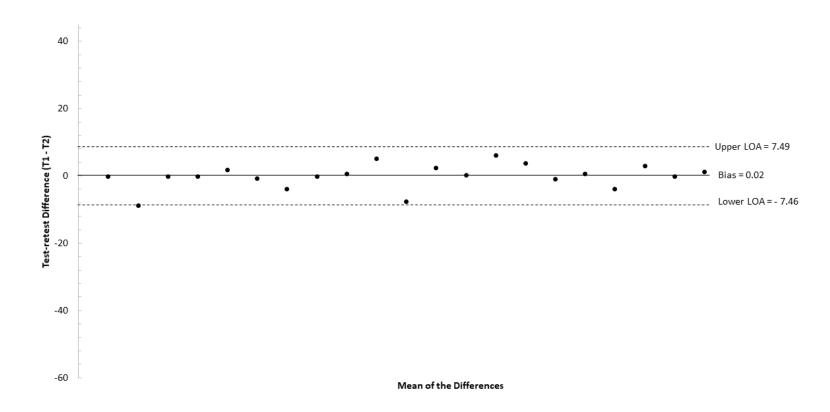

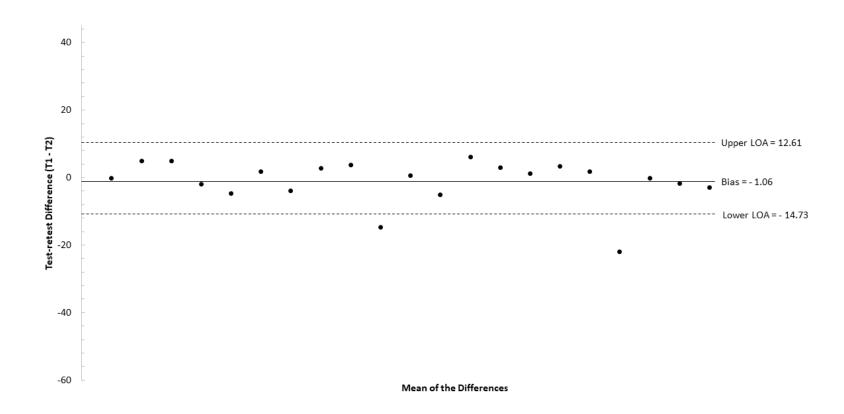

Figure ii: Bland-Altman plot for the agreement of the ABC-6 in a sample of adults with a) unilateral transtibial amputation of vascular etiology, b) unilateral transferoral amputation or bilateral amputation of any etiology (n= 20).

a)

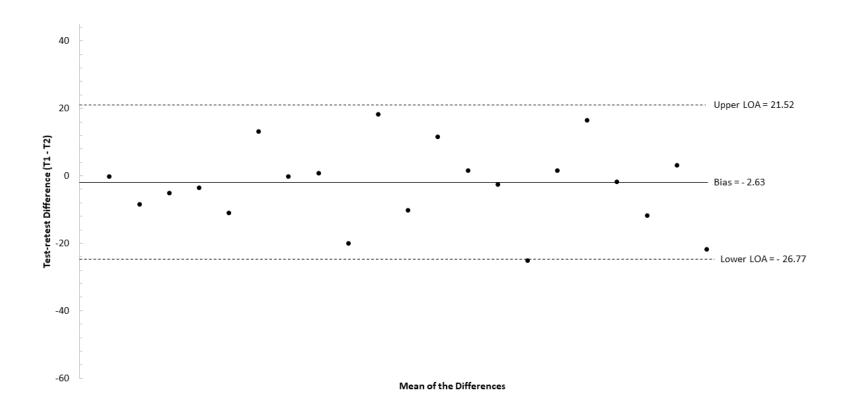

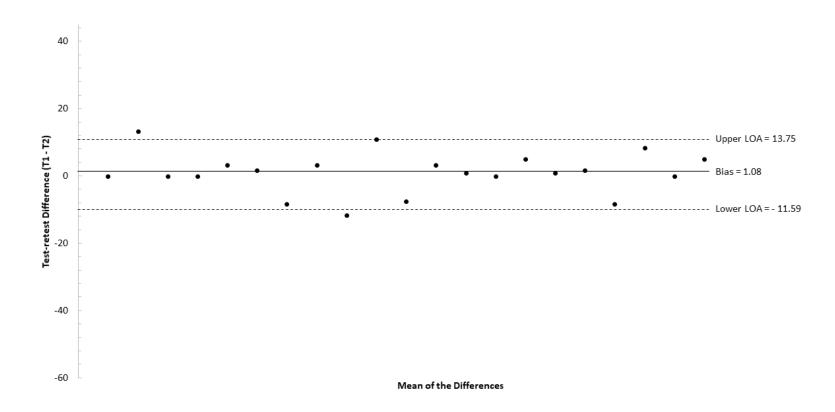

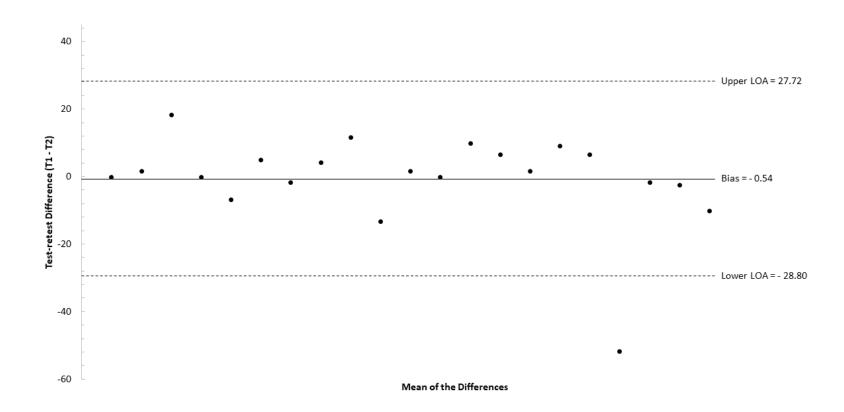

Figure iii: Bland-Altman plot for the agreement between the ABC-6 and the ABC in a sample of adults with a) unilateral transtibial amputation of vascular etiology, b) unilateral transtibial amputation of non-vascular etiology, and c) unilateral transfermoral amputation or bilateral amputation of any etiology (n= 20).

a)





