

## Supplemental Figures

Supplemental Figure 1. a, Immediate post-revascularization imaging with perfusion noted in the right thumb despite no Doppler signal. b, 2 months post-revascularization with Doppler signal present in right thumb pulp.

Supplemental Figure 1a



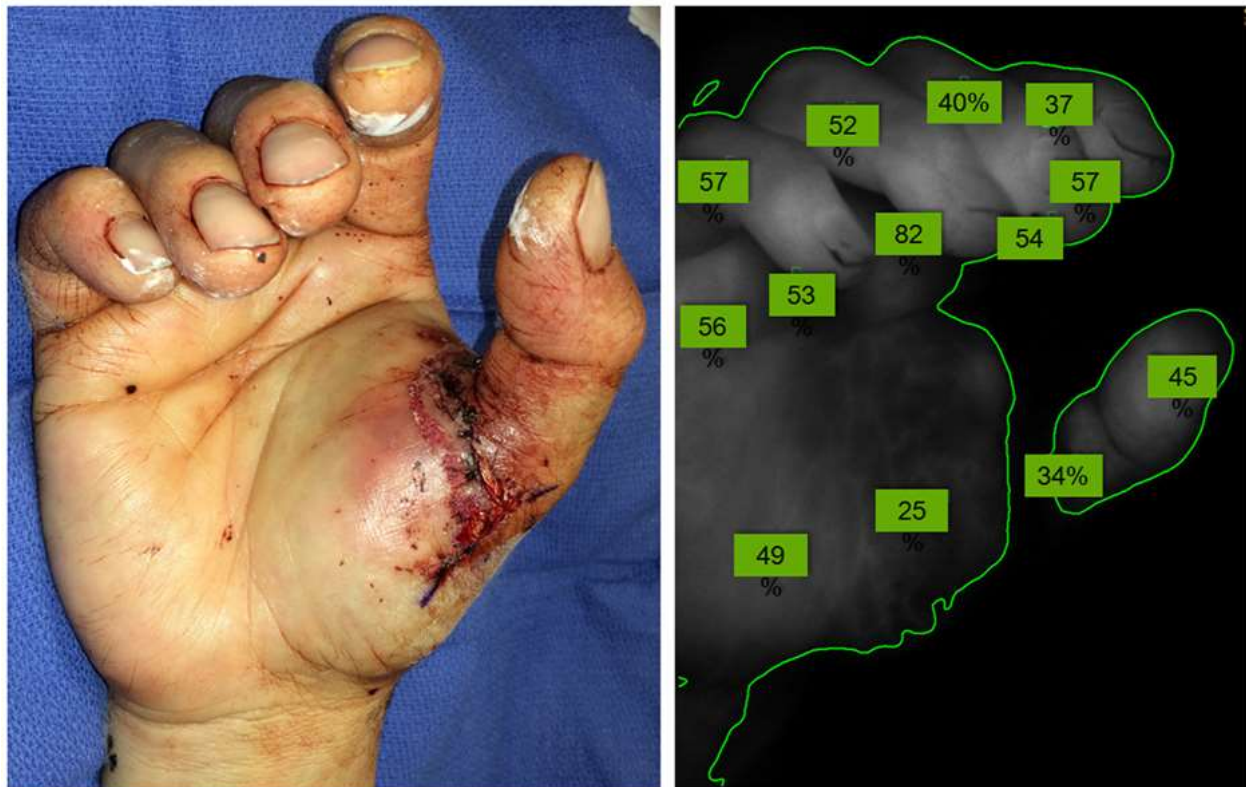

Supplemental Figure 1b

