Expanded Suitability of Ruptured Abdominal Aortic Aneurysms for Total Endovascular Repair Using the Endurant Endograft and Heli-FX EndoAnchors
Andrés Reyes Valdivia et al. *J Endovasc Ther.* 2019;26(2).

Supplemental Figure 1. Bland-Altman plots of (A) neck length and (B) infrarenal neck angulation.

A



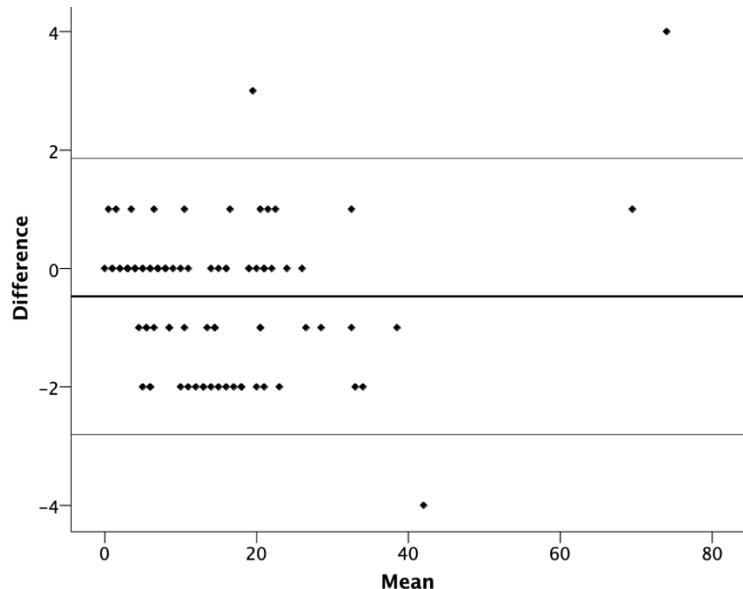

B

